

Lateral pterygoid M.

Medial pterygoid M.

Buccal branch

Mandibular trunk

Auriculotemporal N.

Inferior alveolar N.

Lingual N.

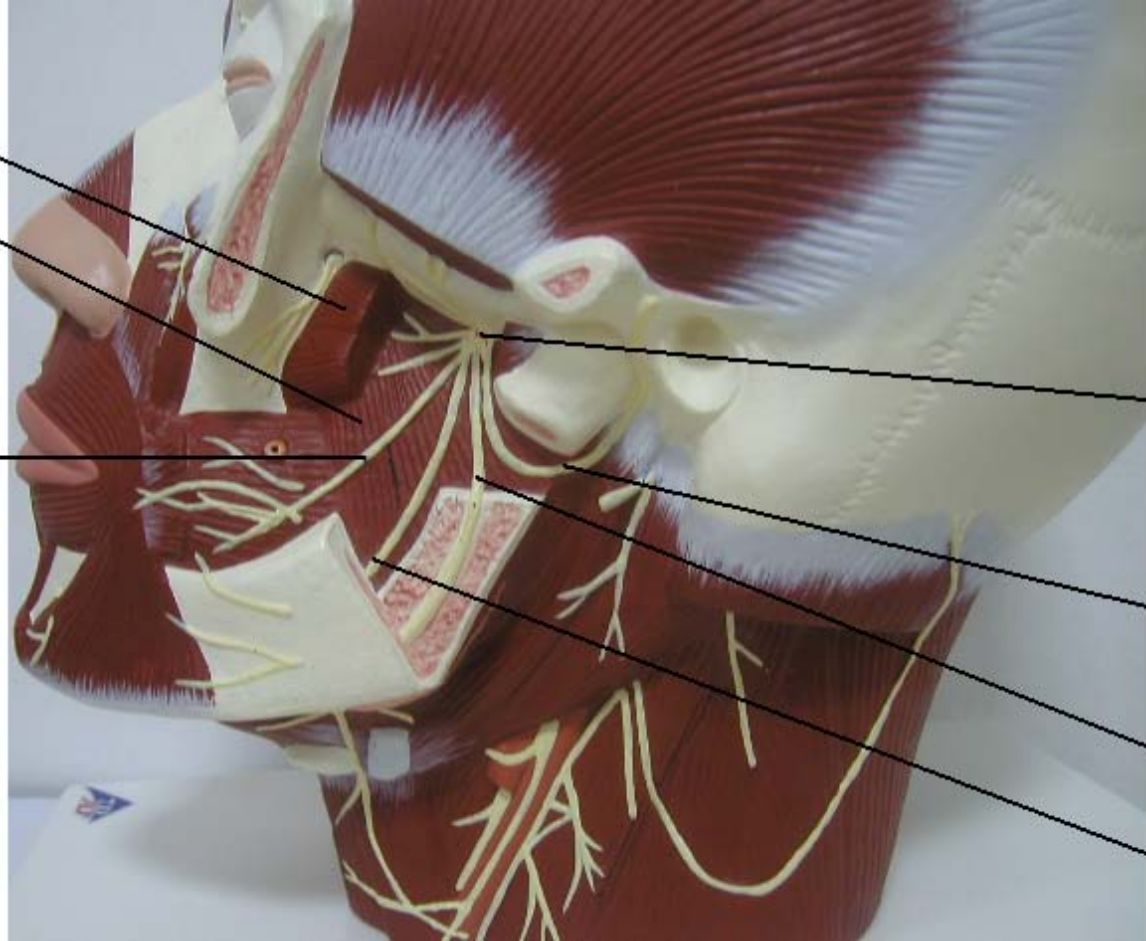

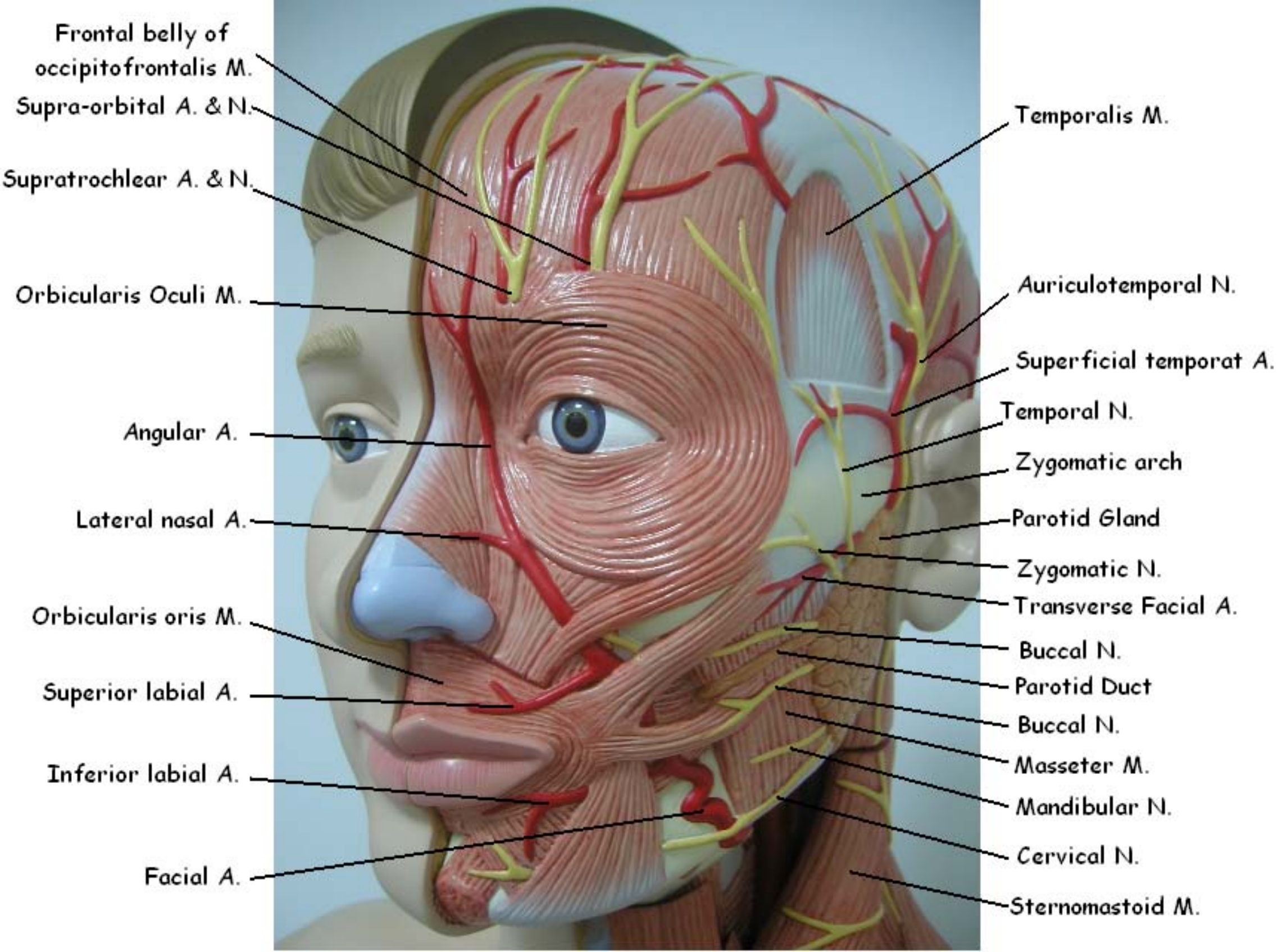

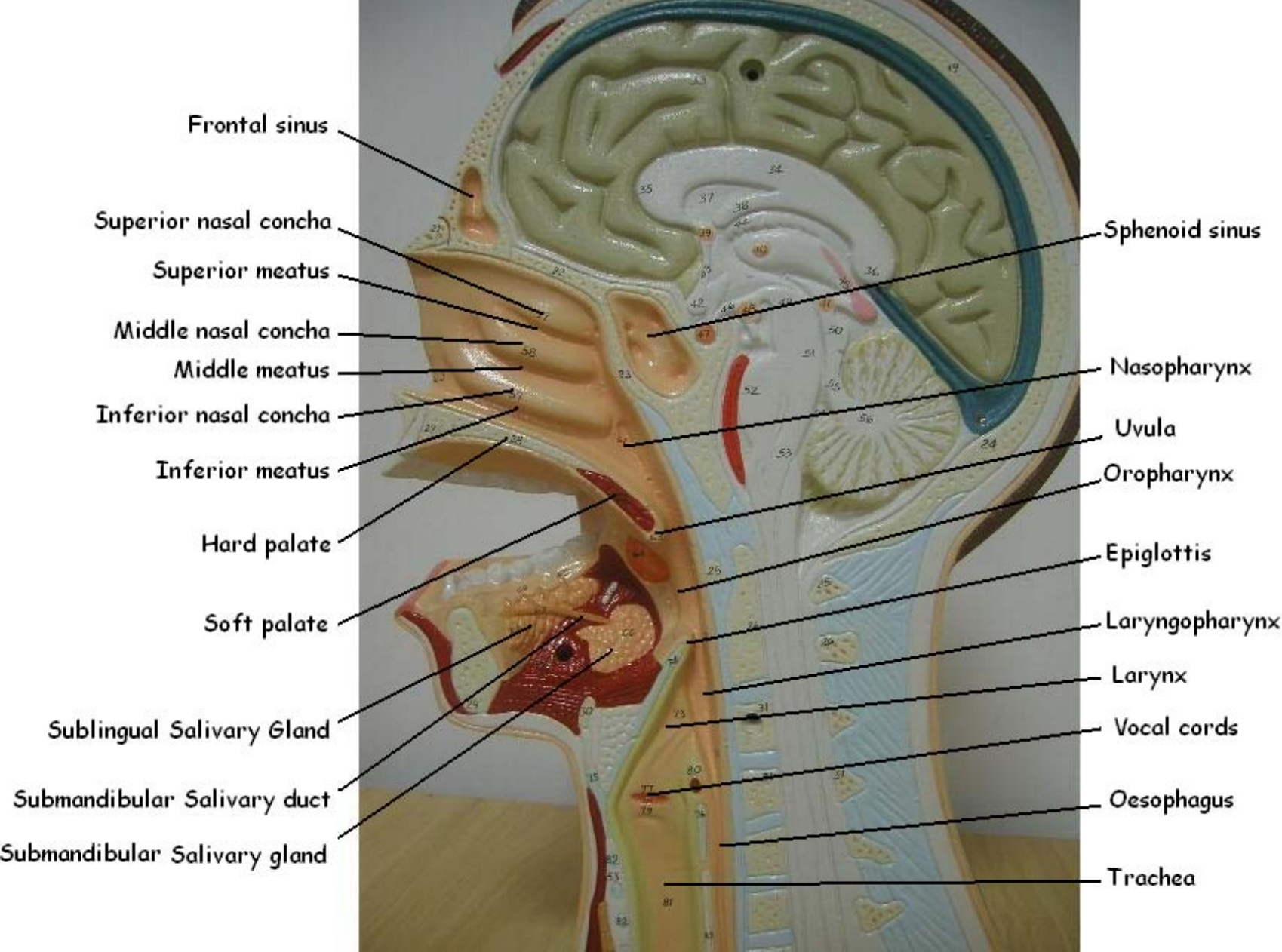

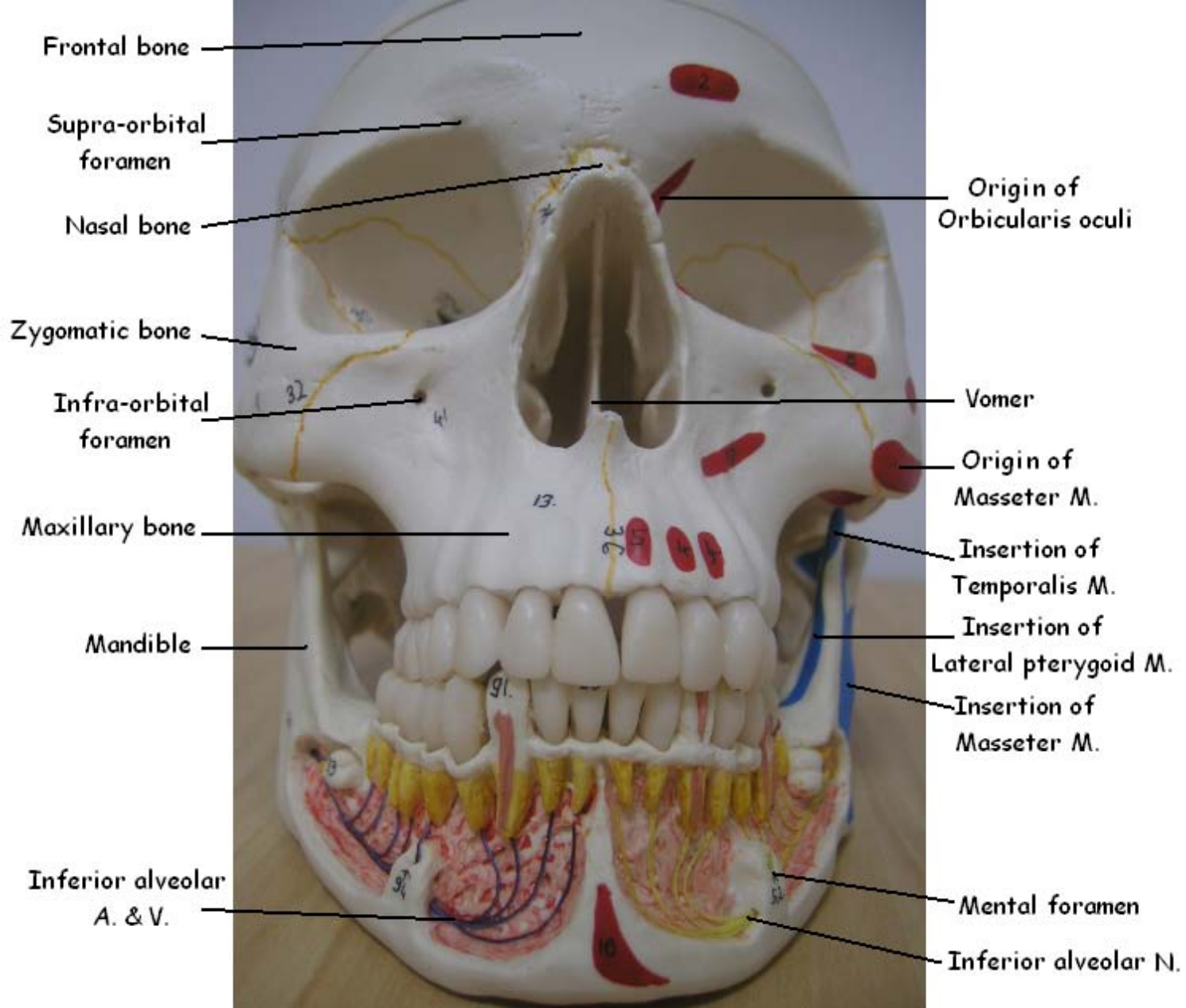

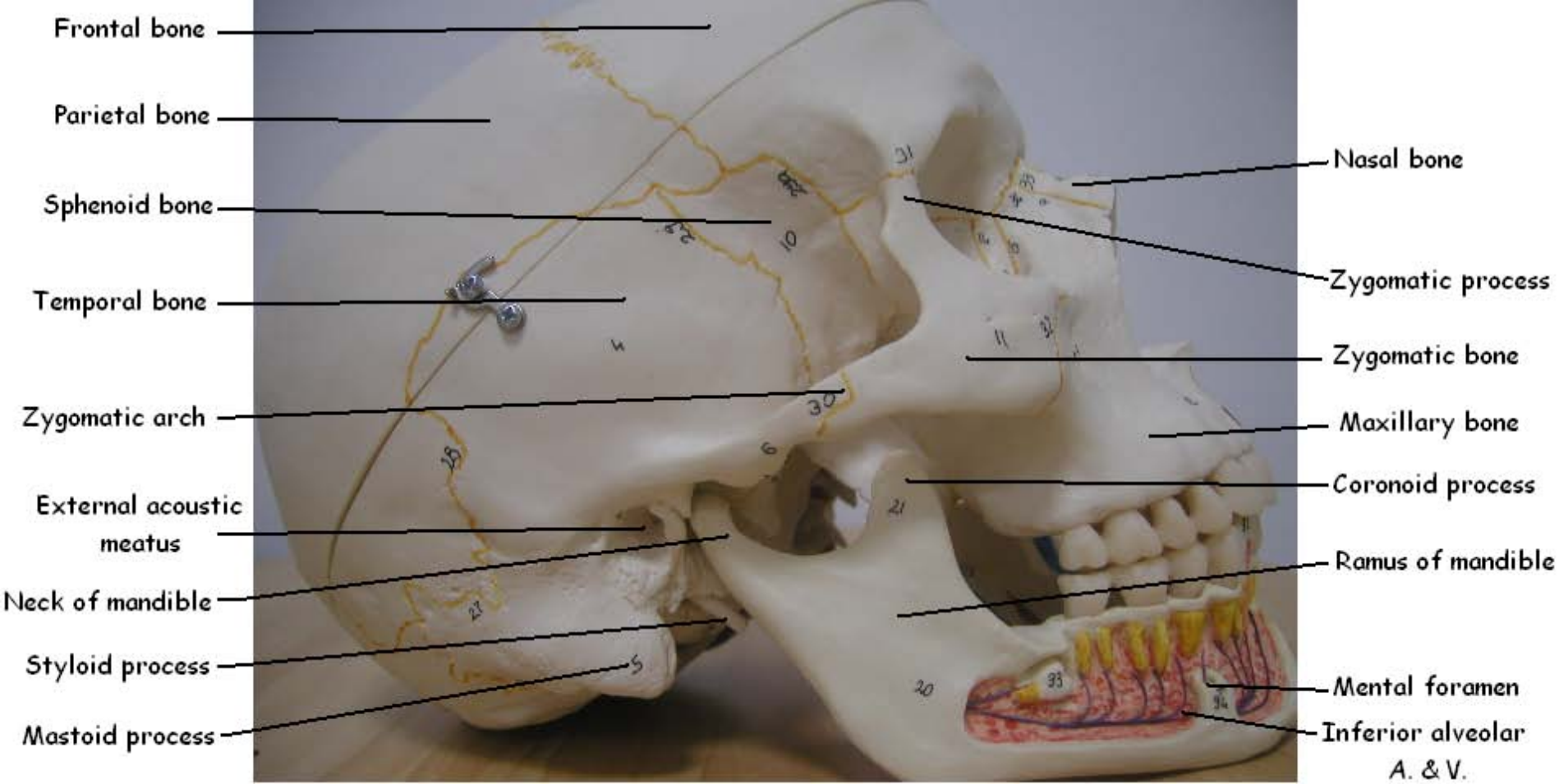

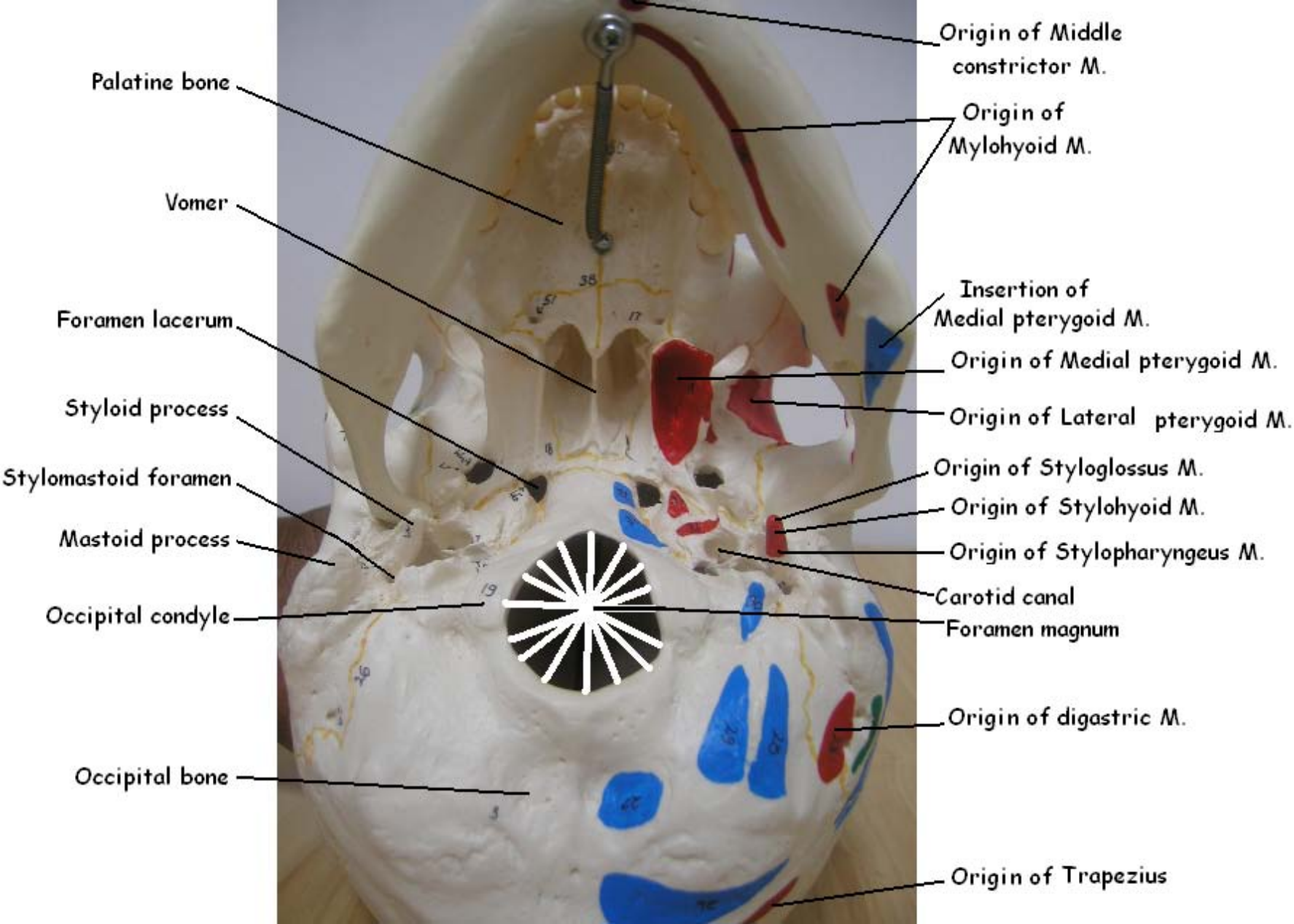

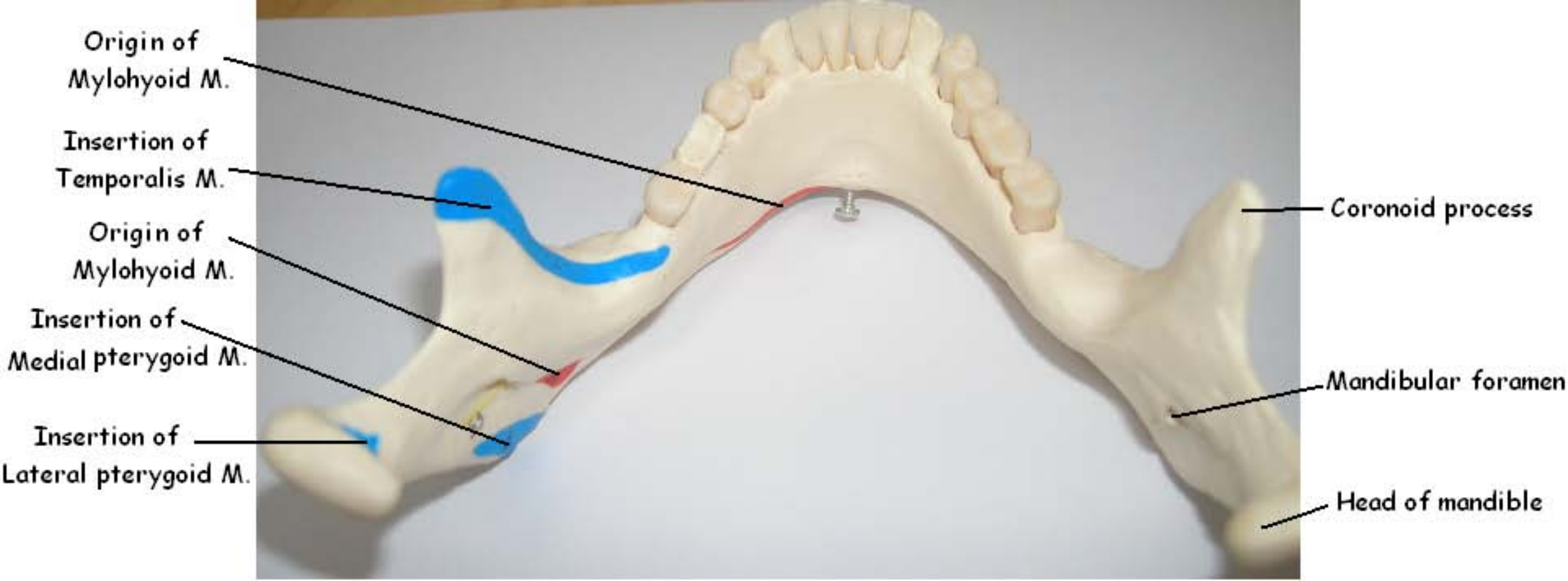

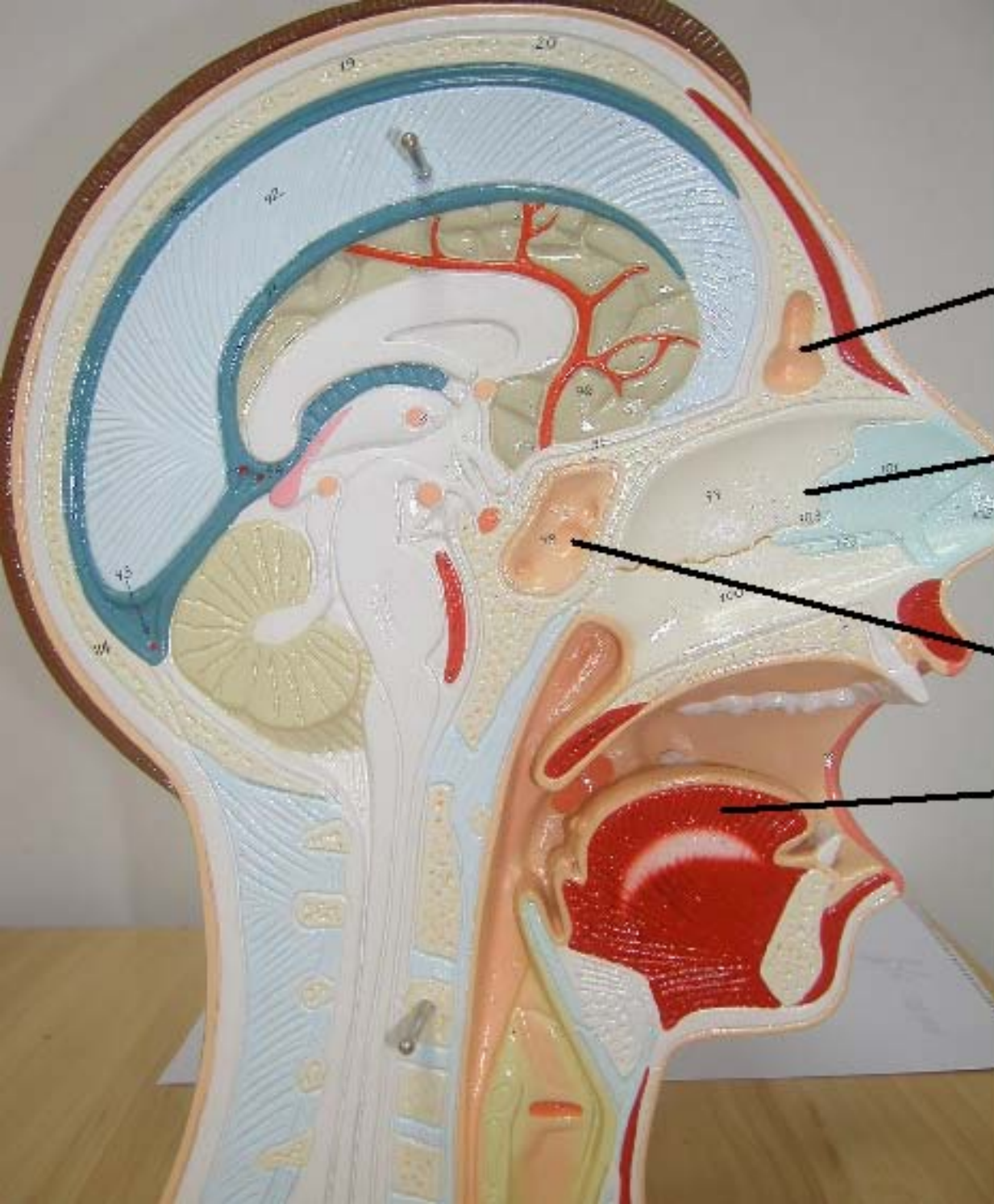

Frontal Sinus

Medial wall of the nose

Sphenoid sinus

Tongue





Temporalis

Superficial temporal A.

Buccinator M.

Internal jugular V.

Internal carotid A.

Maxillary A.

Superior labial A.

Inferior labial A.

Facial A.

External carotid A.

